

Orthopedic Foundation for Animals
Hip Dysplasia Evaluation Report



A Not-for-Profit
Organization

LIBWD FLETCHER REID
registered name

NOREG2273102
registration no.

HYBRID
breed

M
sex

film/test/lab #

08/11/2020
date of birth

956000012471582
tattoo/microchip/DNA profile

10
age at evaluation in months

2273102
application number

07/22/2021
date of report

Owner

MISTY GREEN


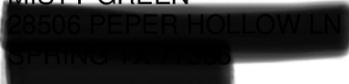

Veterinarian

BRITTMOORE ANIMAL HOSPITAL
1236 BRITTMOORE RD
HOUSTON TX 77043

Preliminary Hip Dysplasia Evaluation Report

_____ **EXCELLENT HIP JOINT CONFORMATION**

superior hip joint conformation as compared with other individuals of the same breed and age

_____ **BORDERLINE HIP JOINT CONFORMATION**

marginal hip joint conformation of indeterminate status with respect to hip dysplasia at this time -- Repeat study in six months

✓

_____ **GOOD HIP JOINT CONFORMATION**

well formed hip joint conformation as compared with other individuals of the same breed and age

_____ **MILD HIP DYSPLASIA**

radiographic evidence of minor dysplastic changes of the hip joints

_____ **FAIR HIP JOINT CONFORMATION**

minor irregularities of the hip joint conformation as compared with other individuals of the same breed and age

_____ **MODERATE HIP DYSPLASIA**

well defined radiographic evidence of dysplastic changes of the hip joints

_____ **SEVERE HIP DYSPLASIA**

radiographic evidence of marked dysplastic changes of the hip joints

RADIOGRAPHIC FINDINGS

- _____ subluxation
_____ remodeling of femoral head/neck
_____ osteoarthritis/degenerative joint disease
_____ shallow acetabula
_____ acetabular rim/edge change

- _____ unilateral pathology _____ left _____ right
_____ transitional vertebra
_____ spondylosis
_____ panosteitis



G.G. KELLER, DVM, MS, DACVR
CHIEF OF VETERINARY SERVICES

Orthopedic Foundation for Animals
BASIC CARDIAC REPORT



A Not-for-Profit
Organization

LIBWD FLETCHER REID
registered name

NOREG2273102
registration no.

HYBRID
breed

M
sex

film/test/lab #

08/11/2020
date of birth

956000012471582
tattoo/microchip/DNA profile

10
age at evaluation in months

2273102
application number

07/21/2021
date of report

Owner

MISTY GREEN
[REDACTED]

Veterinarian

BRITTMOORE ANIMAL HOSPITAL
1236 BRITTMOORE RD
HOUSTON TX 77043

Evaluations of Animals less than 12 months of age can be performed for private use of the owner. However, certification will not be possible at this age.

OFA recommends that the test be repeated when the animal reaches 12 months of age.

TEST: BASIC CARDIAC

RESULTS: Normal cardiovascular examination via auscultation - No evidence of congenital or acquired heart disease was noted. Since acquired heart disease may develop later, these evaluation results remain valid for one year, and annual examinations are recommended to continue to monitor cardiac health.

G.G. KELLER, DVM, MS, DACVR
CHIEF OF VETERINARY SERVICES

Orthopedic Foundation for Animals
PATELLA REPORT



A Not-for-Profit
Organization

LIBWD FLETCHER REID
registered name

NOREG2273102
registration no.

HYBRID
breed

M
sex

film/test/lab #

08/11/2020
date of birth

956000012471582
tattoo/microchip/DNA profile

10
age at evaluation in months

2273102
application number

07/21/2021
date of report

Owner

MISTY GREEN
[REDACTED]
[REDACTED]
[REDACTED]

Veterinarian

BRITTMOORE ANIMAL HOSPITAL
1236 BRITTMOORE RD
HOUSTON TX 77043

Evaluations of Animals less than 12 months of age can be performed for private use of the owner. However, certification will not be possible at this age.

OFA recommends that the test be repeated when the animal reaches 12 months of age.

TEST: PATELLA

RESULTS: The results of the examination submitted to OFA indicate that no evidence of patellar luxation was recognized.

G.G. Keller DVM

G.G. KELLER, DVM, MS, DACVR
CHIEF OF VETERINARY SERVICES

Orthopedic Foundation for Animals
Elbow Dysplasia Evaluation Report



A Not-for-Profit
Organization

LIBWD FLETCHER REID
registered name

NOREG2273102
registration no.

HYBRID
breed

M
sex

film/test/lab #

08/11/2020
date of birth

956000012471582
tattoo/microchip/DNA profile

10
age at evaluation in months

2273102
application number

07/22/2021
date of report

Owner

MISTY GREEN
[REDACTED]

Veterinarian

BRITTMOORE ANIMAL HOSPITAL
1236 BRITTMOORE RD
HOUSTON TX 77043

Preliminary Elbow Dysplasia Evaluation Report

ELBOW JOINTS -- FLEXED LATERAL VIEW

 √ negative for elbow dysplasia L √ R √

ELBOW DYSPLASIA

GRADE I L _____ R _____
GRADE II L _____ R _____
GRADE III L _____ R _____

RADIOGRAPHIC FINDINGS

degenerative joint disease (DJD) L _____ R _____
united anconeal process (UAP) L _____ R _____
fragmented coronoid process (FCP) L _____ R _____
osteochondrosis L _____ R _____

G.G. Keller DVM
G.G. KELLER, DVM, MS, DACVR
CHIEF OF VETERINARY SERVICES

PennHIP Report

Referring Veterinarian: Dr Matthew Dikeman
 Email: bahxrays@gmail.com

Clinic Name: Brittmoore Animal Hospital
 Clinic Address: 1236 Brittmoore Rd.
 Houston, TX 77043
 Phone: (713) 468-8253
 Fax: (713) 468-8995

Patient Information

Client: Green, Misty
 Patient Name: Fletcher
 Reg. Name: LIBWD Fletcher Reid
 PennHIP Num: 159805
 Species: Canine
 Date of Birth: 11 Aug 2020
 Sex: Male
 Date of Study: 06 Jul 2021
 Date of Report: 15 Jul 2021

Tattoo Num: n/a
 Patient ID: 118605
 Registration Num: n/a
 Microchip Num: 985000012471582
 Breed: GOLDENDOODLE CROSS
 Age: 11 months
 Weight: 24 lbs/10.9 kgs
 Date Submitted: 15 Jul 2021

Findings

Distraction Index (DI): Right DI = 0.35, Left DI = 0.34.
 Osteoarthritis (OA): **No radiographic evidence of OA for either hip.**
 Cavitation/Other Findings: No cavitation present.

Interpretation

Distraction Index (DI): The laxity ranking is based on the hip with the greater laxity (larger DI). In this case t 0.35.

OA Risk Category: The DI is between 0.31 and 0.49. This patient is at mild risk for hip OA.

Distraction Index Chart:



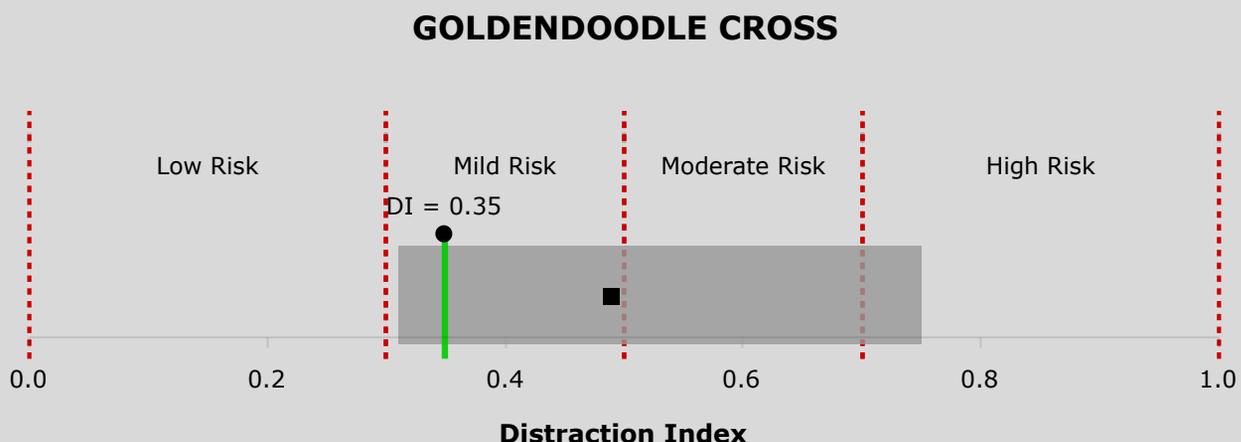

BREED STATISTICS: This interpretation is based on a cross-section of 2157 canine patients of the G CROSS breed in the AIS PennHIP database. The gray strip represents the central 90% range of DIs (0.31 - 0.75 breed. The breed average DI is 0.49 (solid square). The patient DI is the solid circle (0.35).

SUMMARY: The degree of laxity (DI = 0.35) falls within the central 90% range of DIs for the breed. This laxity places the hip at a mild risk to develop hip OA. **No radiographic evidence of OA for either hip.**